Skin diagram

Nerves
Epidermis
Dermis
Hypodermis
Hair follicle
Artery & vein
Arrector pili muscle
Adipose tissue
Sweat gland
Sweat duct
Sebaceous gland
Dermal papilla
Sweat pore
Hairs

Epidermis

Stratum corneum
Stratum lucidum
Stratum granulosum
Stratum spinosum
Stratum basale

Hair

Hair root
Hair shaft
Arrector pili
Hair bulb
Cuticle
Cortex
Medulla
Matrix

Bones

Long bone – Location?
Short bone – Location?
Irregular bone – Location?
Sesamoid bone – Location?
Flat bone – Location?

Bone parts

Articular cartilage
Epiphysis
Diaphysis
Epiphyseal plate
Cancellous bone
Compact bone
Periosteum
Medullary cavity
Bone marrow

Bones

Skull
Clavicle
Scapula
Humerus
Ulna
Radius
Coxa
Femur
Patella
Fibula
Tibia
Sacrum
Phalanges
Metacarpals
Carpals
Metatarsals
Tarsals
Mandible
Cervical vertebrae
Thoracic vertebrae
Lumbar vertebrae
Coccyx
True ribs
False ribs
Floating ribs
Sternum

Skull

Parietals
Temporals
Frontal
Sphenoid
Occipital
Ethmoid
Maxilla
Zygomatic
Palatine
Lacrimal
Nasal
Vomer

Honors Questions

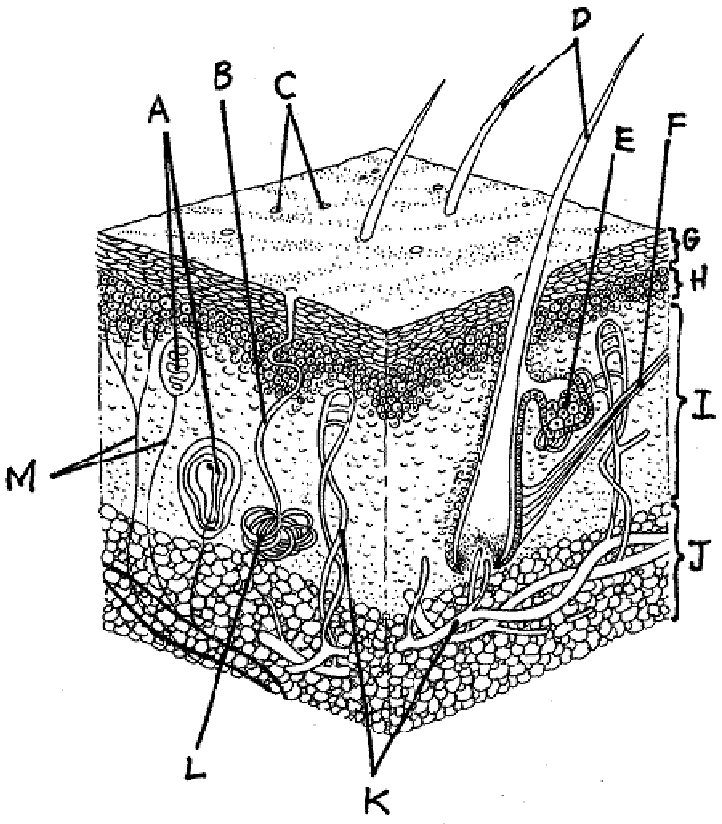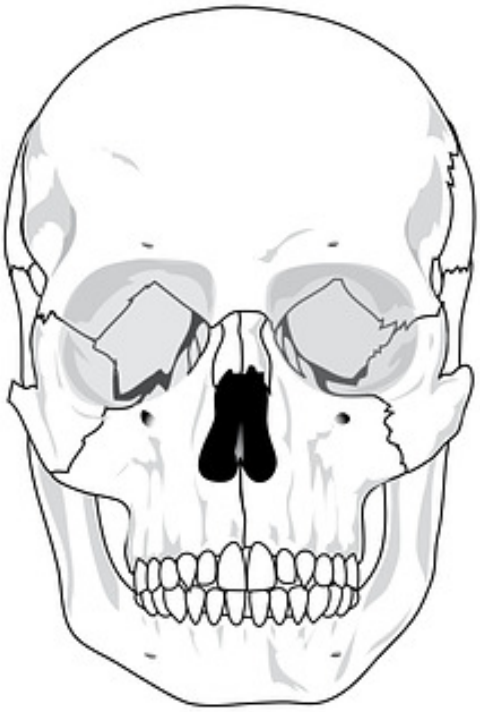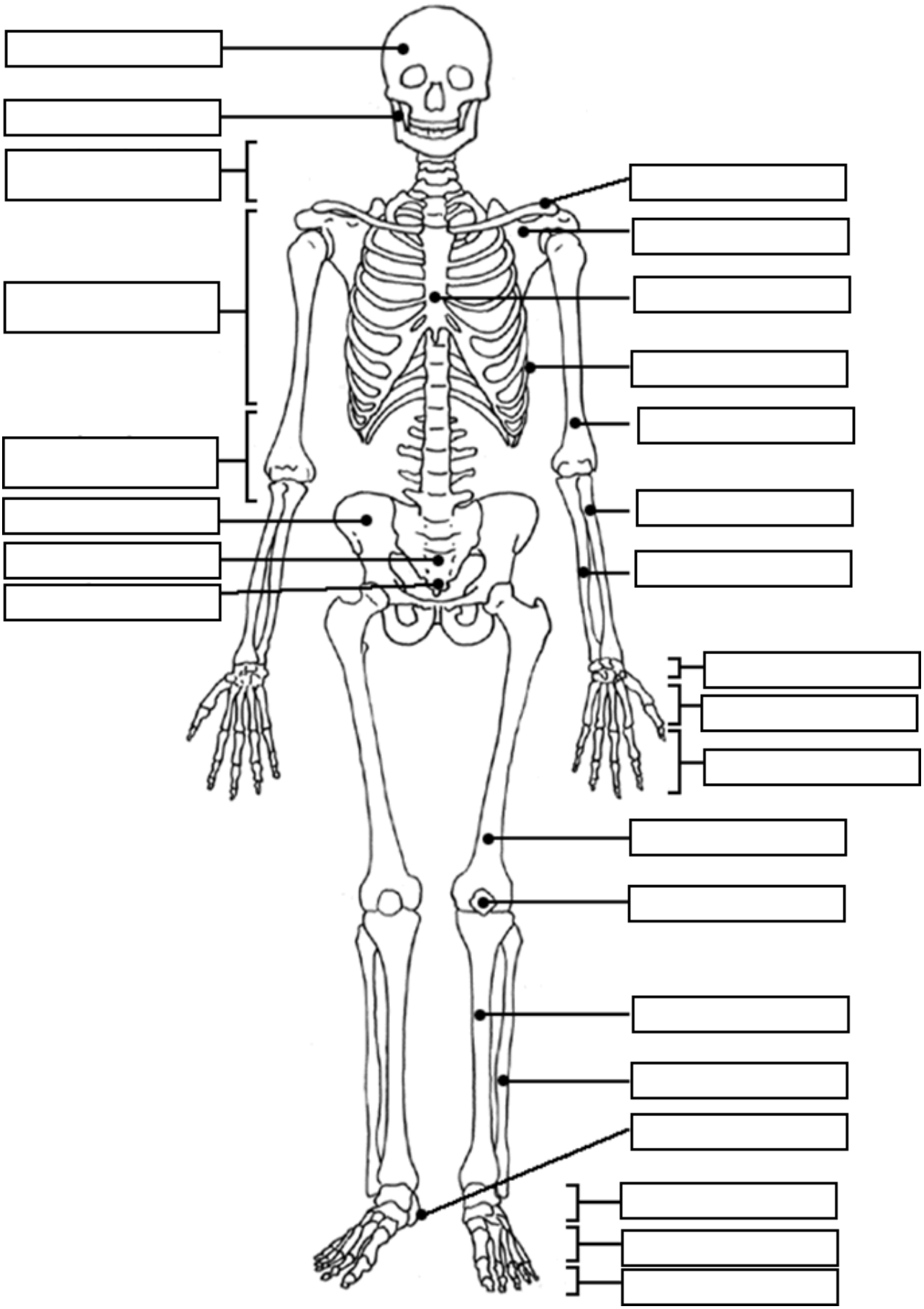
A
B
C
D
E
F
G
H
I
J
K
L
M